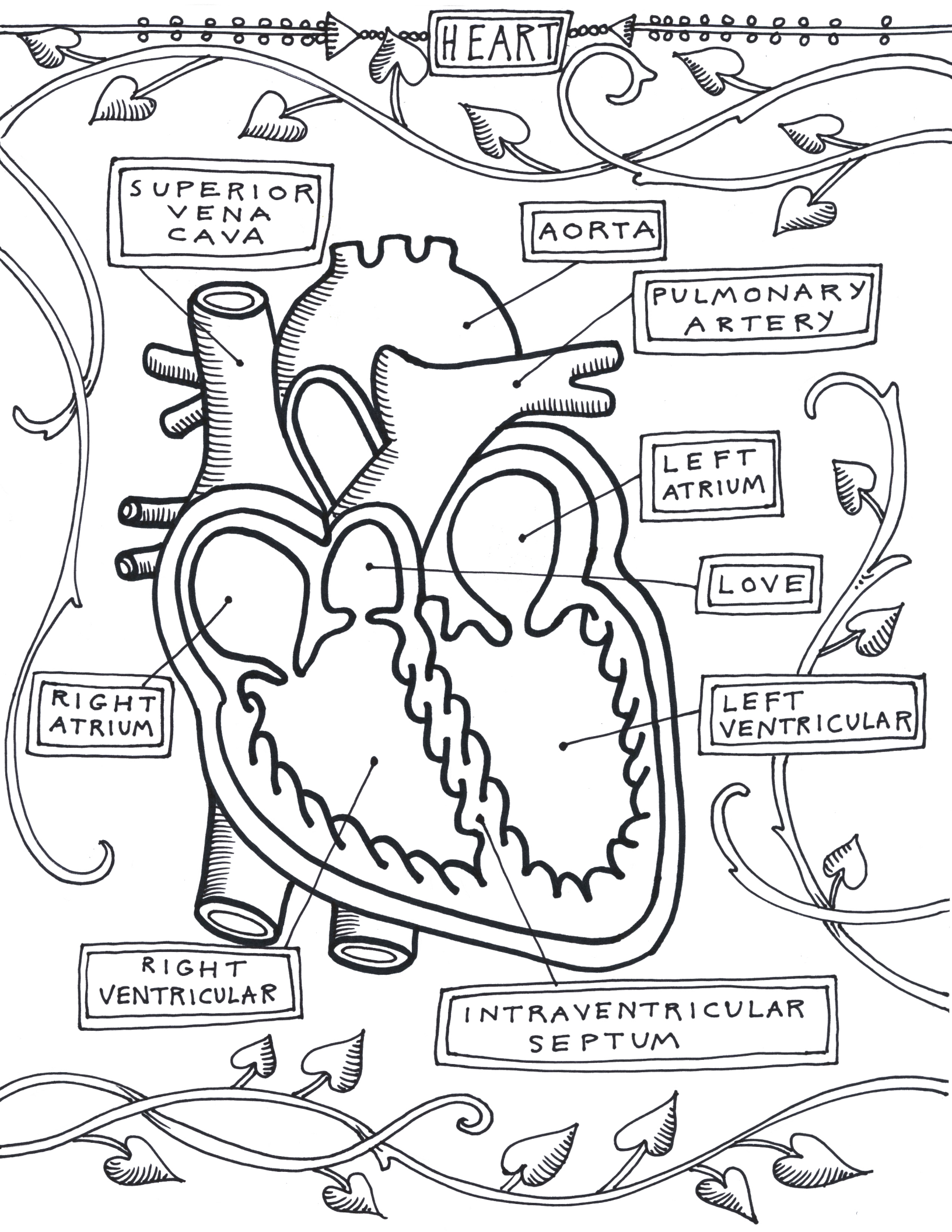




HEART

SUPERIOR
VENA
CAVA

AORTA

PULMONARY
ARTERY

LEFT
ATRIUM

LOVE

LEFT
VENTRICULAR

RIGHT
ATRIUM

RIGHT
VENTRICULAR

INTRAVENTRICULAR
SEPTUM